Skeletal Bones, Pelvis



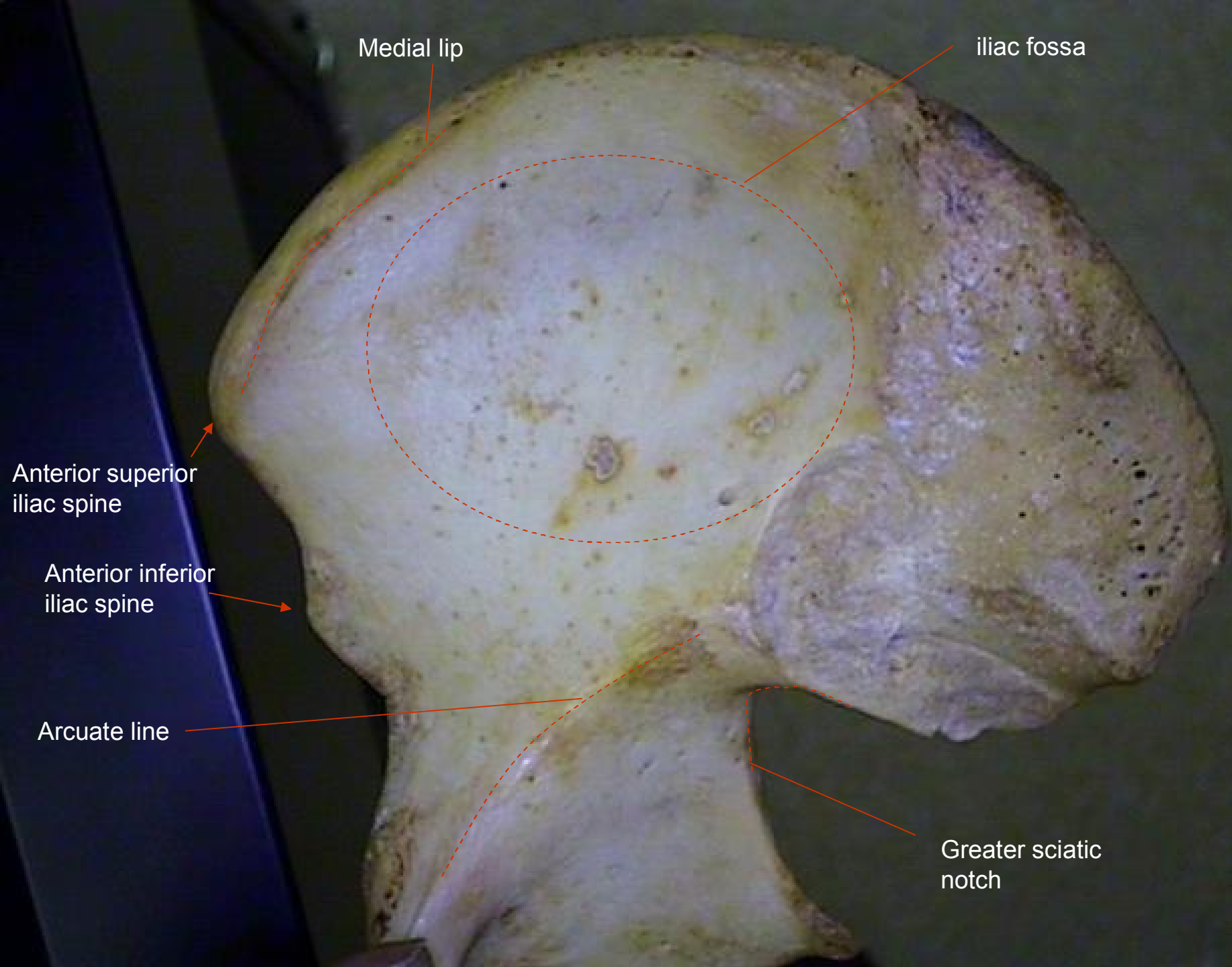

Pectinate line

Ischial spine

Lesser sciatic notch

Superior pubic ramus

Ischial ramus





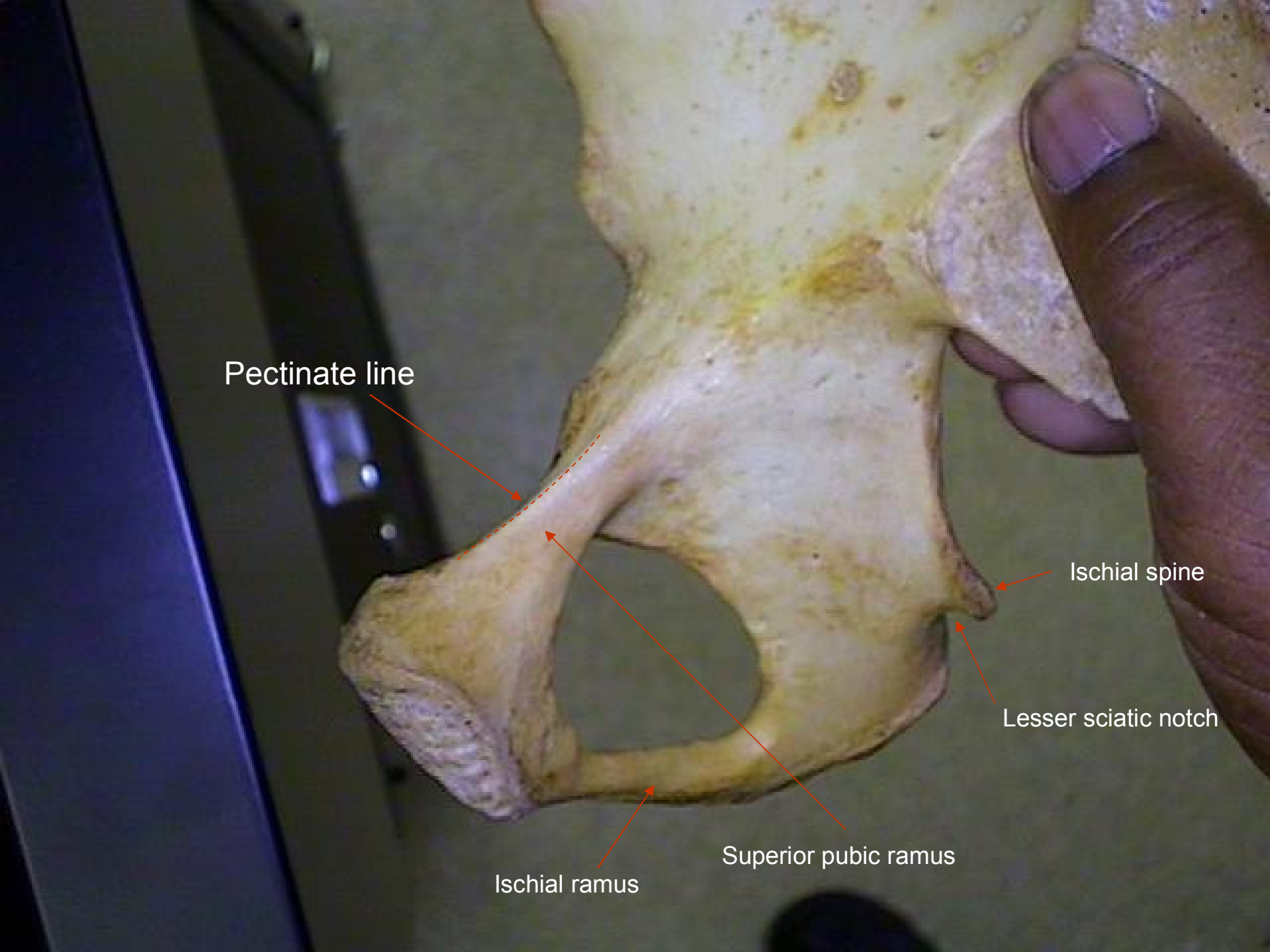

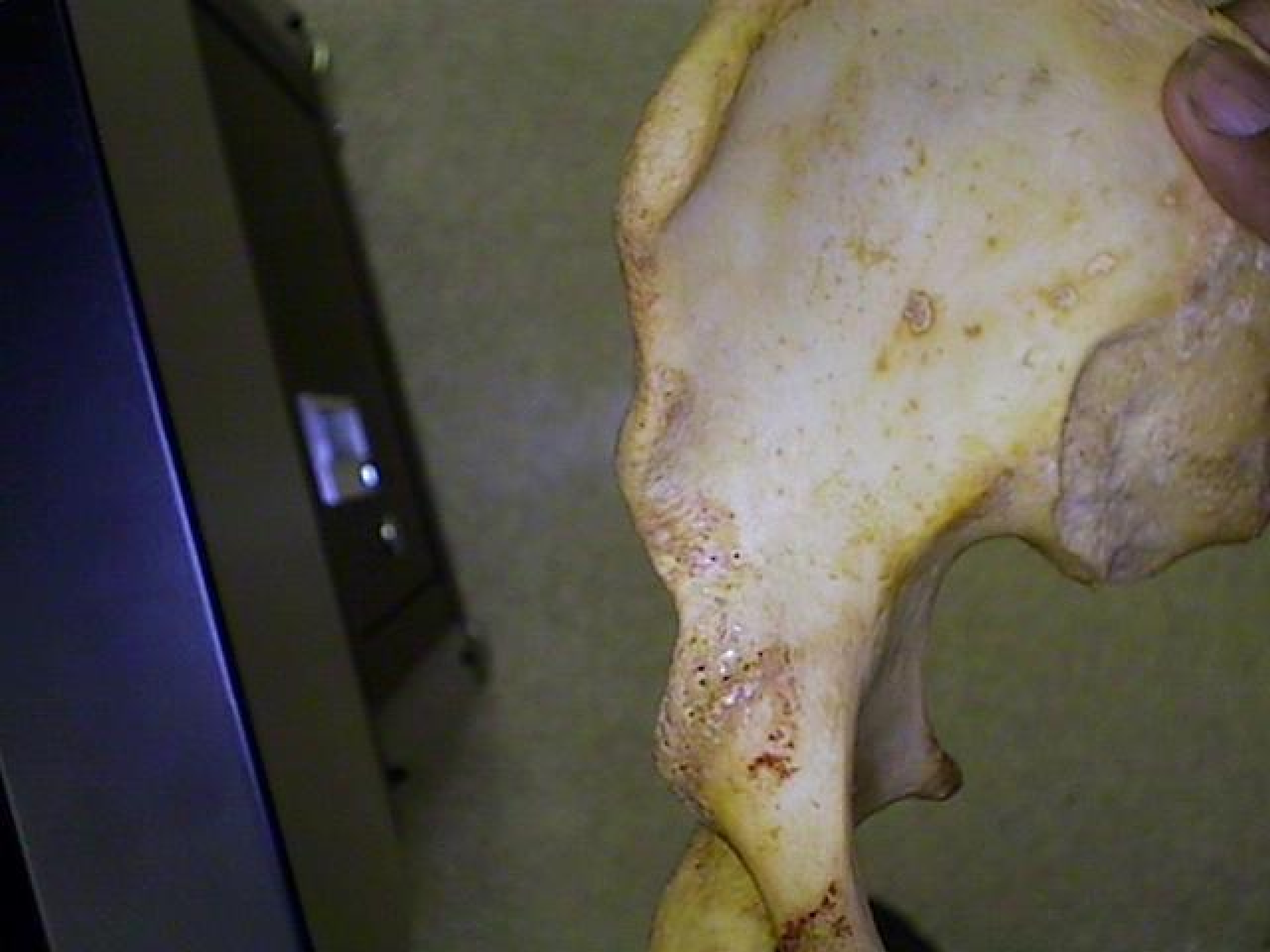

Acetabular fossa

Ischial
tuberosity

Superior
pubic ramus

Obturator
foramen

ischial ramus

Inferior pubic
ramus





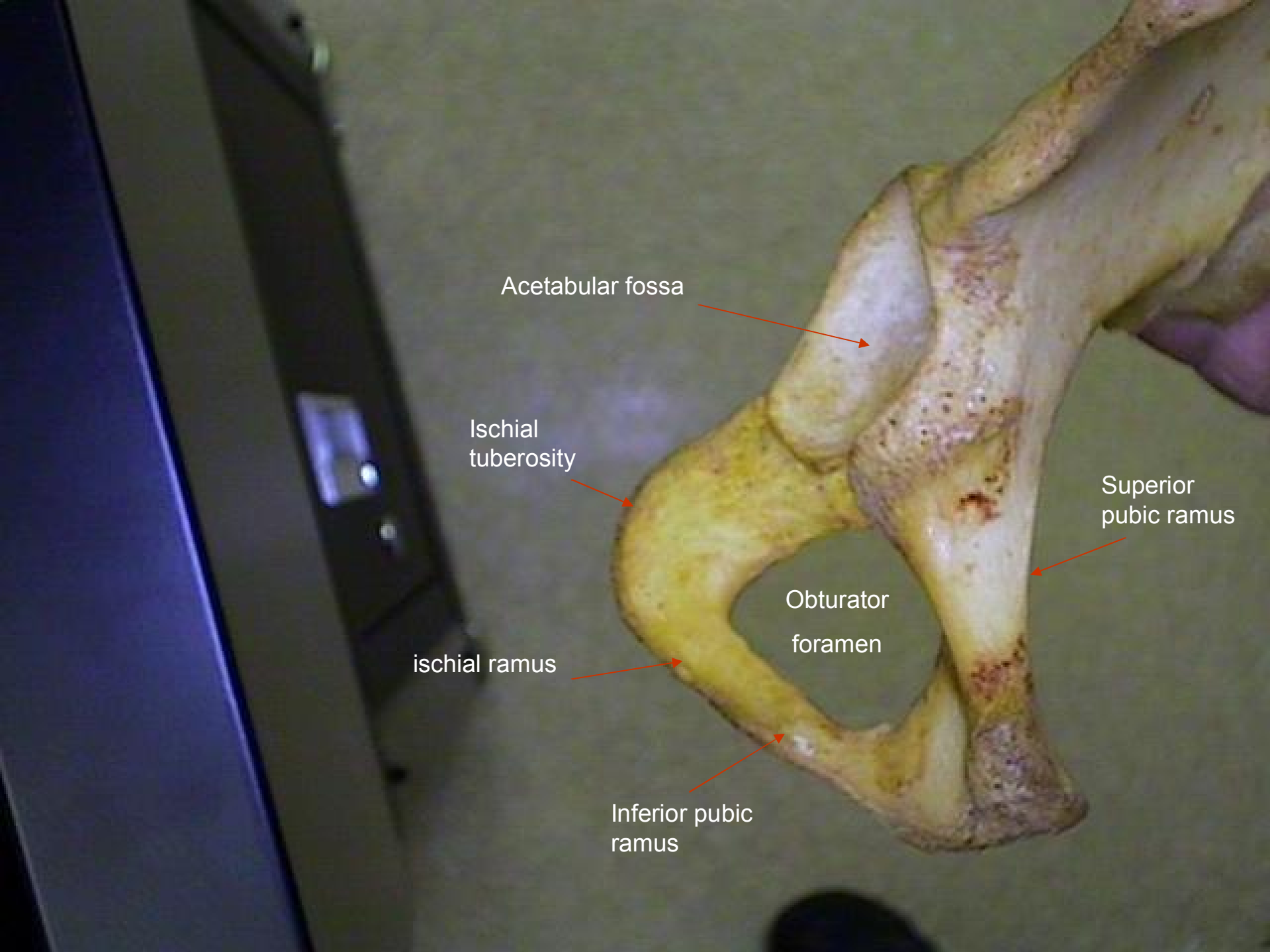

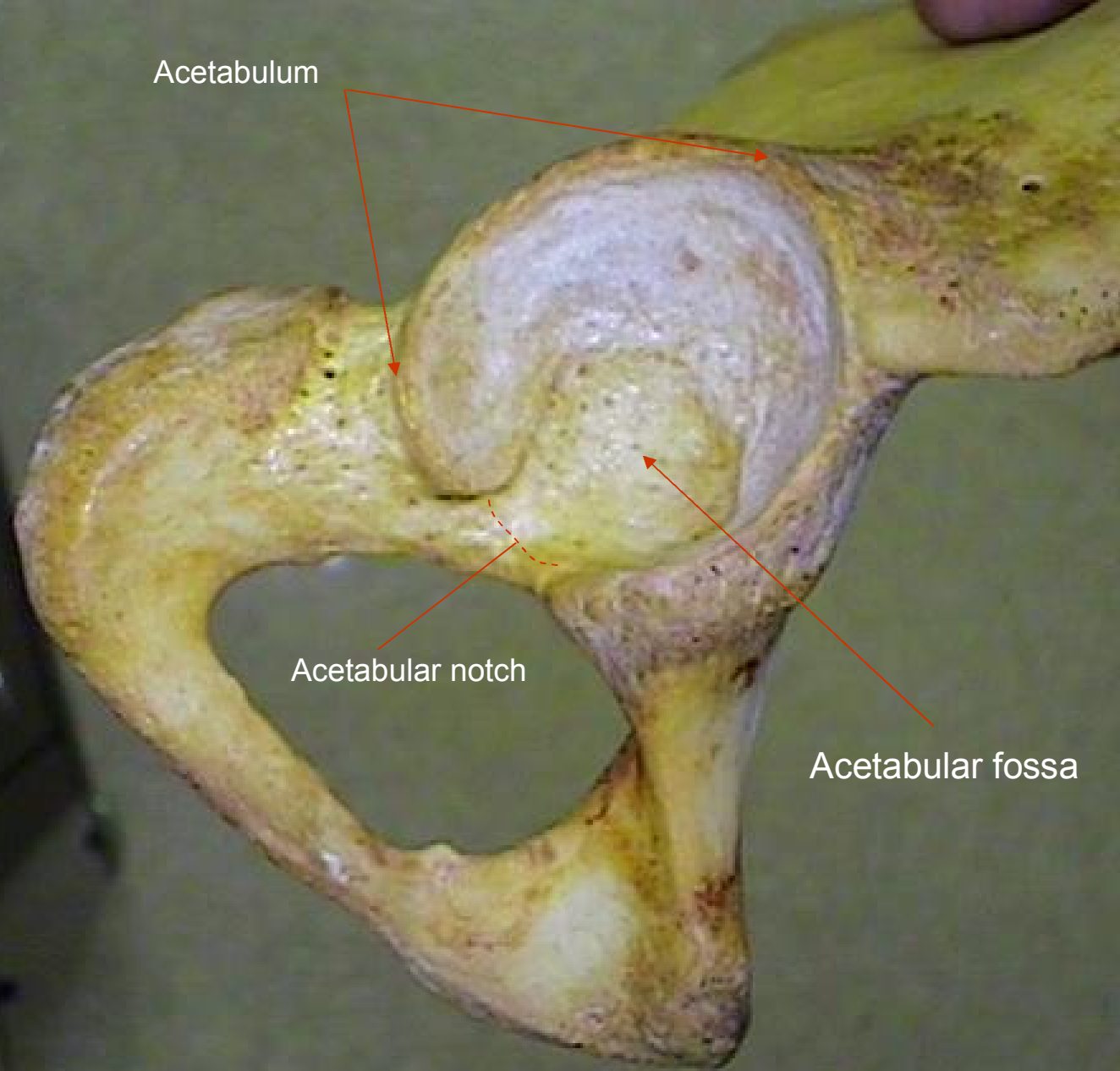

Acetabulum

Acetabular notch

Acetabular fossa



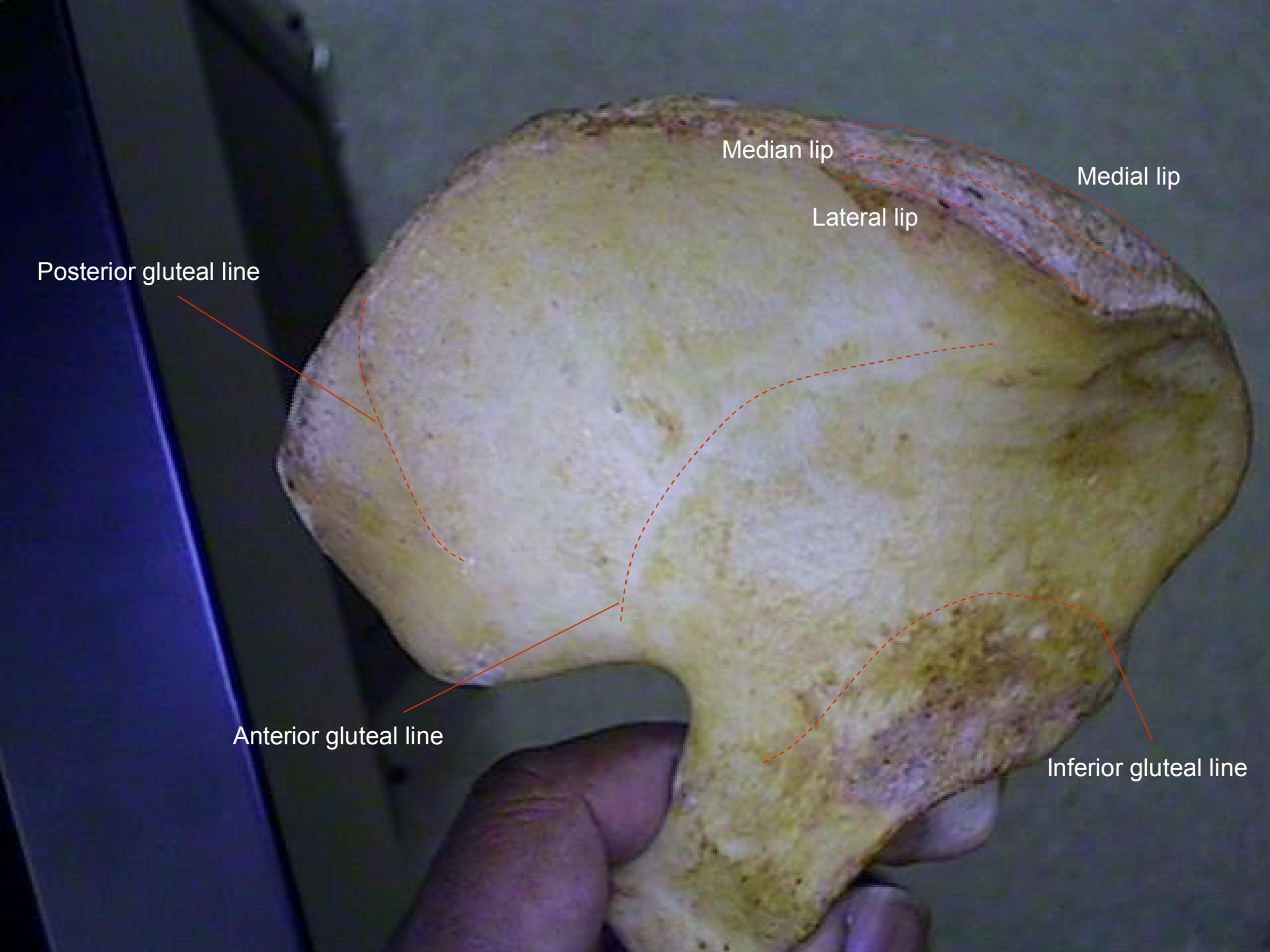

Median lip

Medial lip

Lateral lip

Posterior gluteal line

Anterior gluteal line

Inferior gluteal line





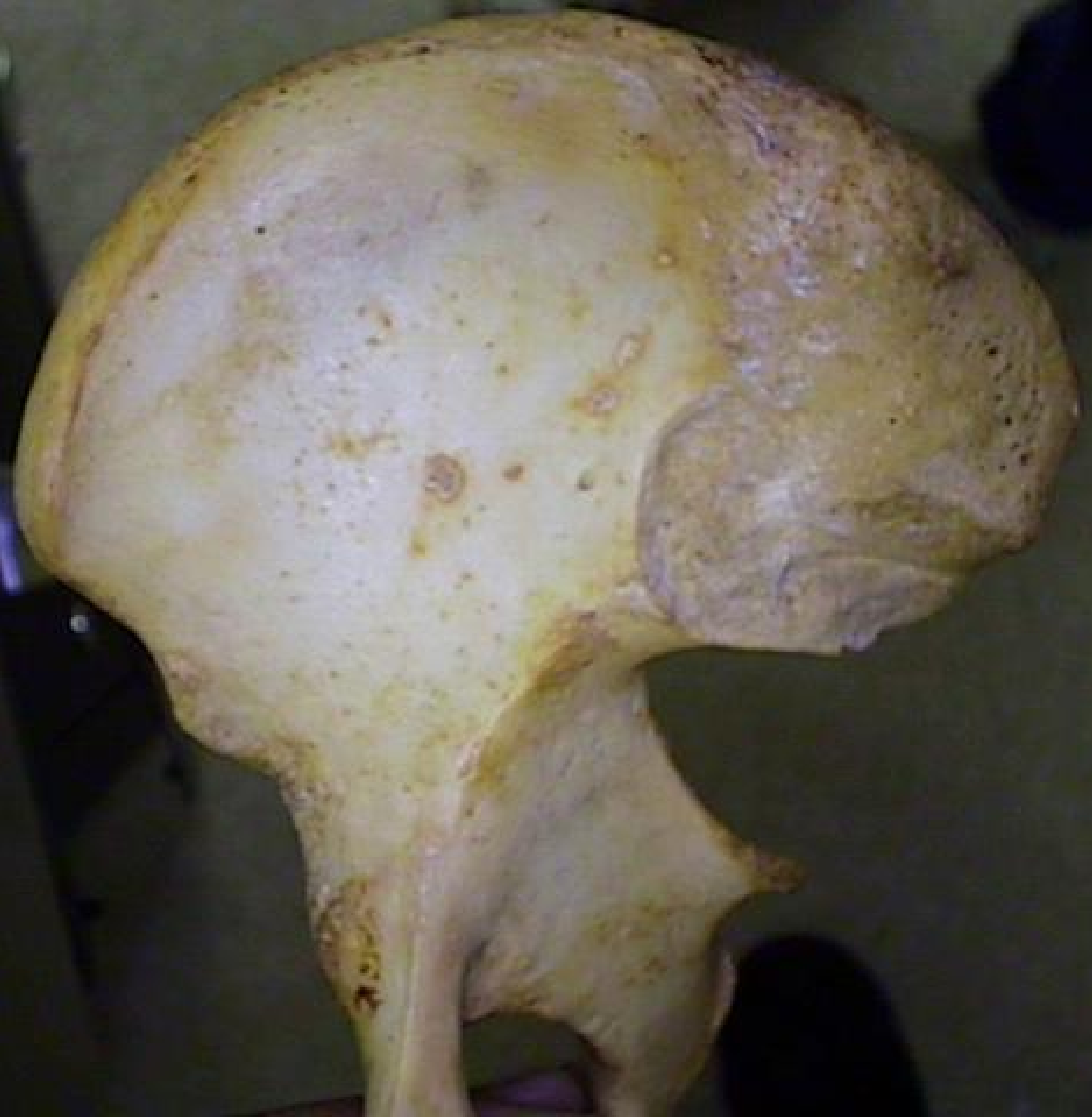

Ischial tuberosity

